Fall 2020 Rounds

Evidence Based Dentistry Rounds
Periodontics

Group 4
Team A1
October 28th 2020

Rounds Team

- ► Group Leader: Dr. Grady
- ► Specialty Leader: Dr. Kofina
- Project Team Leader: D4- Luke Weston
- Project Team Participants: D1- Elise Austin; D2-Grant Karlsson-Ellifson; D3- Nicole Reitz

George

- ▶ 78 Y.O. Greek Male
- CC: "I broke my tooth over Covid and I want an implant to replace it."
- ▶ Long time patient of the school, since 2001, and has had successful implants in the past.

Medical History

- ▶ Current & past:
 - ► High B.P.
 - ► Medications: Triamterene-hydrochlorthiazid 25 mg, flaxseed oil, fish oil
 - ▶ NKDA

Dental History

- ► Missing: #1, 2, 3, 16, 17, 18, 29, 32
- ► Fractured: #7
- ▶ Implants: #3, 18, 29
- ▶ Endo: 10, 12
- ▶ PFM Crowns: #8, 9, 10, 12
- Gold Crowns: 13, 14, 15, 19, 30 and planned #31
- ► Gold Inlay: #5
- Resins: #4 MOD, #6 MF, #11 FIL, #22F, 23F, 24F, 25F, and 26 F

Odontogram



Radiographs

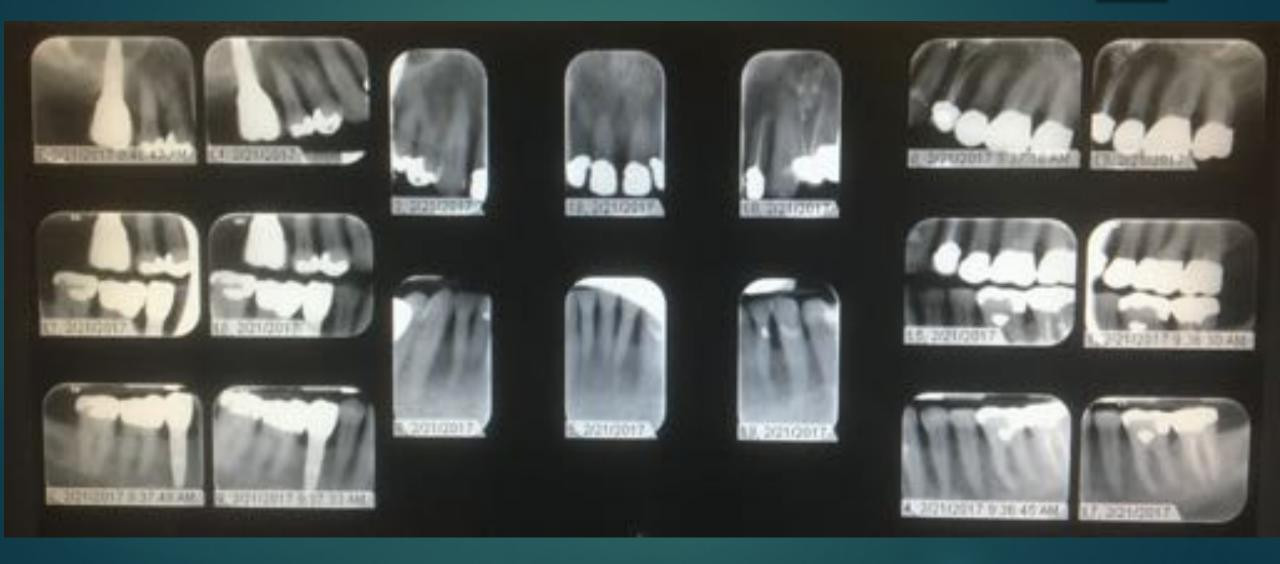



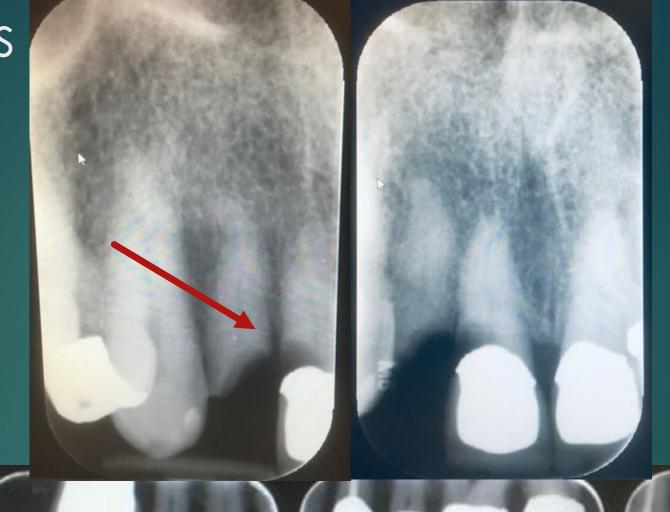

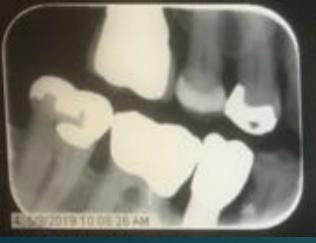

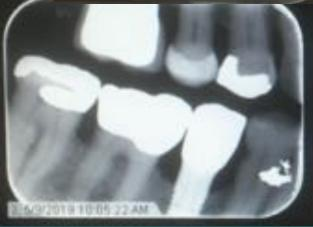

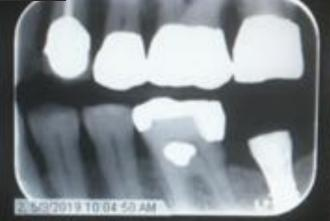

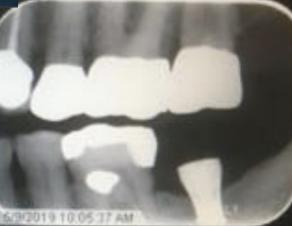

Radiographic Findings

- #7 broken at gingival level
- Recurrent distal caries under crown #8

Clinical Findings

- #7 broken at gingival level with caries
- ▶ #8 has distal caries under PFM crown

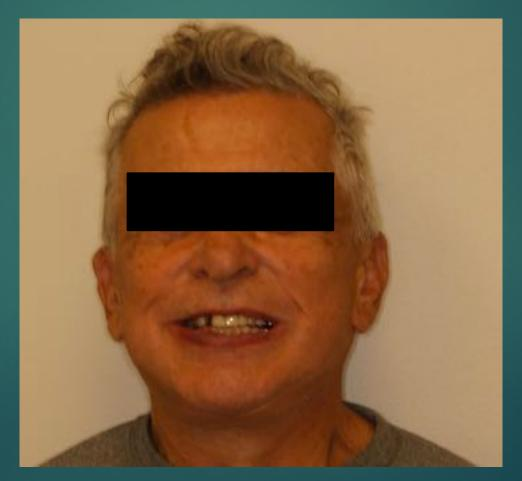

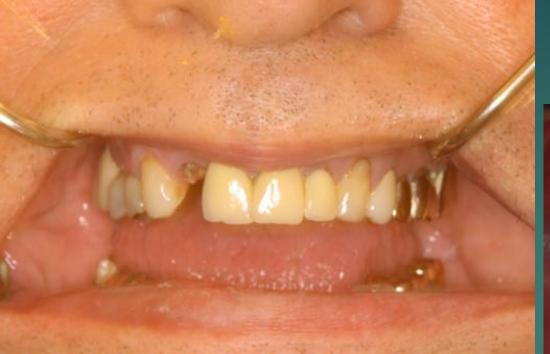

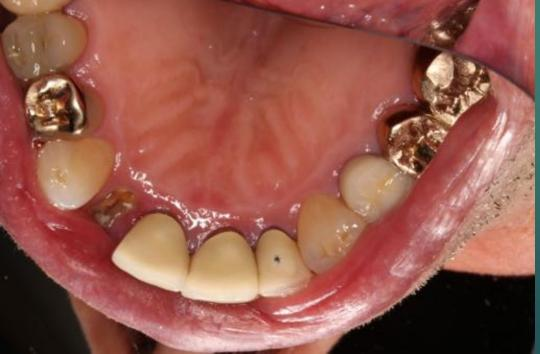

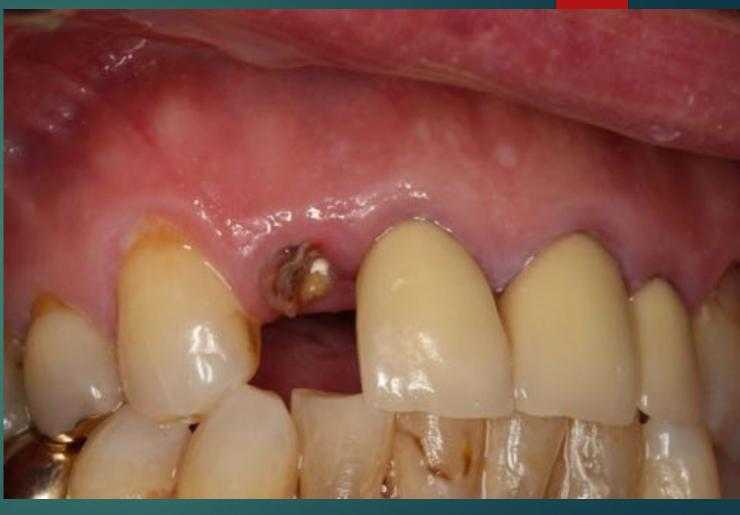

Periodontal Charting

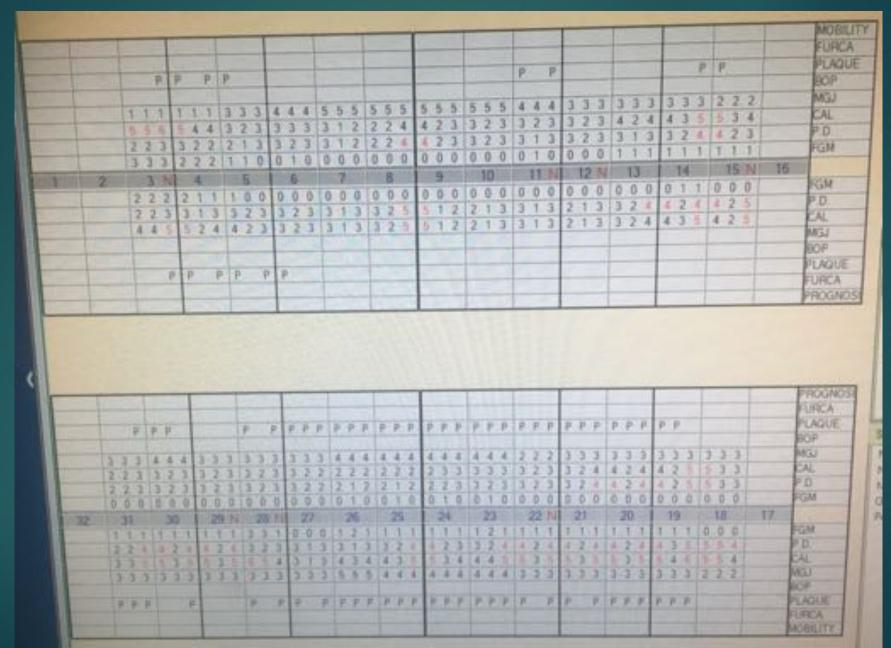

Diagnosis

▶ None Restorable #7 and 8..... However!

Problem List

► Caries, Missing Teeth, Esthetics

Conclusions: D4

For best esthetic outcome: RCT#7 and bury to save bone levels and immediate implant with delayed loading