

Peri-implantitis

Mucositis

- ▶ Inflammation and ulceration in soft tissues
- ▶ Considered reversible
- ▶ BOP
- ▶ Edema of soft tissue
- ▶ No loss of supporting bone

Peri-implantitis

- ▶ Crater-like bone defect
- ▶ BOP
- ▶ Non-mobile
- ▶ >4mm PD



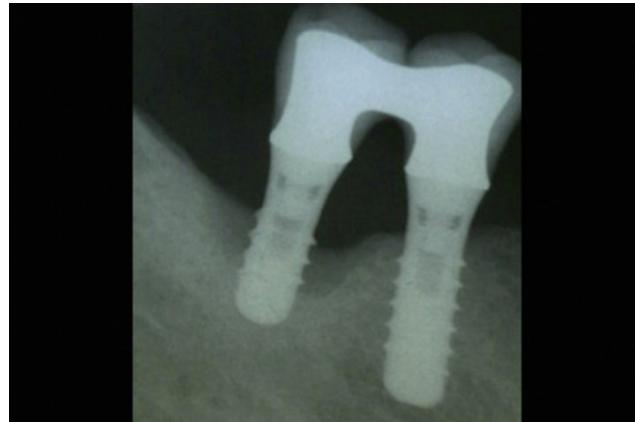

Etiology of Peri-implantitis

- ▶ Periodontitis
- ▶ Bone-modeling within 1 week of placement
- ▶ *Staphylococcus aureus*
- ▶ Smoking
- ▶ Lack of Compliance
- ▶ Iatrogenic



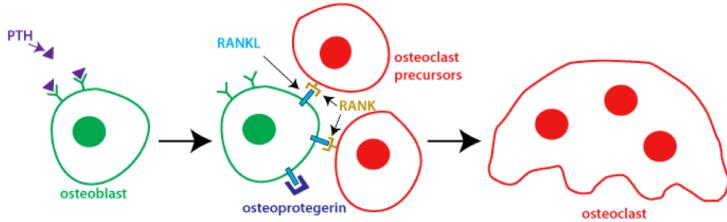

J Periodontol. 2018 Jun;89 Suppl 1:S267-S290. doi: 10.1002/JPER.16-0350.

Head Face Med. 2014; 10: 34.